

Radiological Detection of Cardiac Amyloid: MRI with Pathological Correlation

Description

Cardiac involvement in light chain and transthyretin amyloidosis is commonly encountered by radiologists. Cardiac MRI is the primary imaging modality for cardiac amyloid (CA) with high sensitivity and specificity. However, other cardiac conditions can mimic CA, potentially affecting the accuracy of diagnosis. Knowledge of these mimics will help improve diagnosis and management of CA.

This activity is designed to educate trainees and radiologists on the typical and atypical findings of cardiac amyloidosis on cardiac MRI and nuclear medicine. This will reduce positive and false negative interpretations and lead to improved diagnosis.

Learning Objectives

Upon completing this activity, the reader should be able to:

- Describe classic imaging findings of cardiac amyloidosis on cardiac magnetic resonance.
- Identify the mimics of cardiac amyloidosis on cardiac magnetic resonance imaging.
- Explain the role of nuclear medicine in the diagnosis of cardiac amyloidosis.

Target Audience

- Radiologists
- Related Imaging Professionals

Authors

Navpreet Kaur Khurana, MBBS;
Saurabh Jha, MD.

Affiliations: University of Pennsylvania, Department of Radiology, Philadelphia, Pennsylvania (Dr Khurana);

Department of Radiology, Hospital of University of Pennsylvania, Philadelphia, Pennsylvania (Dr Jha)

Commercial Support

None

Accreditation/ Designation Statement

This activity has been planned and implemented in accordance with the accreditation requirements and policies of the Accreditation Council for Continuing Medical Education (ACCME) through the joint providership of IAME and Anderson Publishing.

IAME is accredited by the ACCME to provide continuing medical education for physicians. IAME designates this enduring material for a maximum of 1 AMA PRA Category 1 Credits™. Physicians should claim only the credit commensurate with the extent of their participation in the activity.

Instructions

This activity is designed to be completed within the designated time period. To successfully earn credit, participants must complete the activity during the

valid credit period. To receive CME credit, you must:

1. Review this article in its entirety.
2. Log into your account or create an account (new users).
3. Complete the post-test and review the discussion and references.
4. Complete the evaluation.
5. Print your certificate.

Estimated time for completion:
1 hour

Date of release and review:
November 1, 2023

Date of review: October 9, 2024

Expiration date: October 31, 2025

Disclosures

Planner: Erin Simon Schwartz, MD, discloses no relevant financial relationships with any ineligible companies.

Authors: Navpreet Kaur Khurana, MBBS, discloses no relevant financial relationships with ineligible companies. Saurabh Jha, MD,, discloses no relevant financial relationships with ineligible companies.

IAME has assessed conflict of interest with its faculty, authors, editors, and any individuals who were in a position to control the content of this CME activity. Any identified relevant conflicts of interest have been mitigated. IAME's planners, content reviewers, and editorial staff disclose no relationships with ineligible entities.

Radiological Detection of Cardiac Amyloid: MRI with Pathological Correlation

Navpreet Kaur Khurana, MBBS; Saurabh Jha, MD

Approximately 50% of patients with light chain (AL) amyloidosis have cardiac amyloidosis (CA) and 30% of patients over 75 years with heart failure with preserved ejection fraction have transthyretin (ATTR) amyloidosis.¹ Cardiac MRI (cMRI) is the primary imaging modality for CA, with a high sensitivity and specificity for evaluating AL and ATTR. However, the diagnostic accuracy and clinical relevance of the MRI findings depend on the pretest probability of these conditions.² Although over 50 proteins cause amyloidosis, AL and ATTR are most commonly responsible for cardiac amyloidosis.³

The AL type includes multiple myeloma, monoclonal gammopathy of undetermined significance (MGUS), and Waldenstrom macroglobulinemia, while the ATTR type is typically age-related or results from a mutation in transthyretin. Various laboratory, imaging, and histopathological investigations (Table) are undertaken to detect and monitor systemic amyloidosis according to the type of protein involved.

Cardiac amyloidosis can cause a low-voltage electrocardiogram.

Table. Diagnosis of Cardiac Amyloidosis

Types	<ul style="list-style-type: none"> • Light chain (AL) • Transthyretin (ATTR)
Lab Investigations	<ul style="list-style-type: none"> • B-type natriuretic peptide (BNP) • Serum free light chains (kappa & lambda) • Serum immunofixation electrophoresis • Troponin I or Troponin T • Prealbumin • Renal function test • Urinalysis
Imaging	<ul style="list-style-type: none"> • Echocardiography • Cardiac MR • Technetium-99 pyrophosphate scan
Histopathology	<ul style="list-style-type: none"> • Endomyocardial biopsy • Abdominal fat pad biopsy • Solid organ biopsy

Deposition of amyloid protein can increase myocardial and valve thickness and left ventricle (LV) mass, cause bi-atrial enlargement and pericardial/pleural effusions. The disease disproportionately affects the basal segments of the heart and often spares the apical segments. Pathognomonic findings of CA are rarely present. Mostly, findings of CA are nonspecific and can mimic those of other diseases. Cardiac findings often must be contextualized with extracardiac signs. For example, in the absence of a monoclonal

protein in serum or urine, increased myocardial pyrophosphate (PYP) uptake has >99% specificity and positive predictive value for cardiac ATTR amyloidosis.⁴

Cardiac MRI

On cMRI, cardiac amyloidosis typically leads to diffuse subendocardial or transmural late gadolinium enhancement (LGE) and elevated native T1 and extracellular volume (ECV), dark blood pool on LGE images, inversion of time to myocardial and blood

Affiliations: Department of Radiology, University of Pennsylvania, Philadelphia, Pennsylvania (Dr Khurana) Department of Radiology, Hospital of University of Pennsylvania, Philadelphia, Pennsylvania (Dr Jha)

Keywords: Cardiac amyloid, CMR, Late gadolinium enhancement

Figure 1. ATTR amyloidosis. An elderly patient with chronically increased shortness of breath and fatigue. Four-chamber balanced-steady state free precession (b-SSFP) MRI (A) shows asymmetric thickening of the LV septum (arrow). LGE in the LVOT (B, arrow). Four-chamber (C) shows extensive enhancement, particularly in the septum, reflecting the basal preponderance of amyloidosis. Native T1 was also elevated (not shown). Endomyocardial biopsy confirmed wild-type ATTR amyloidosis.



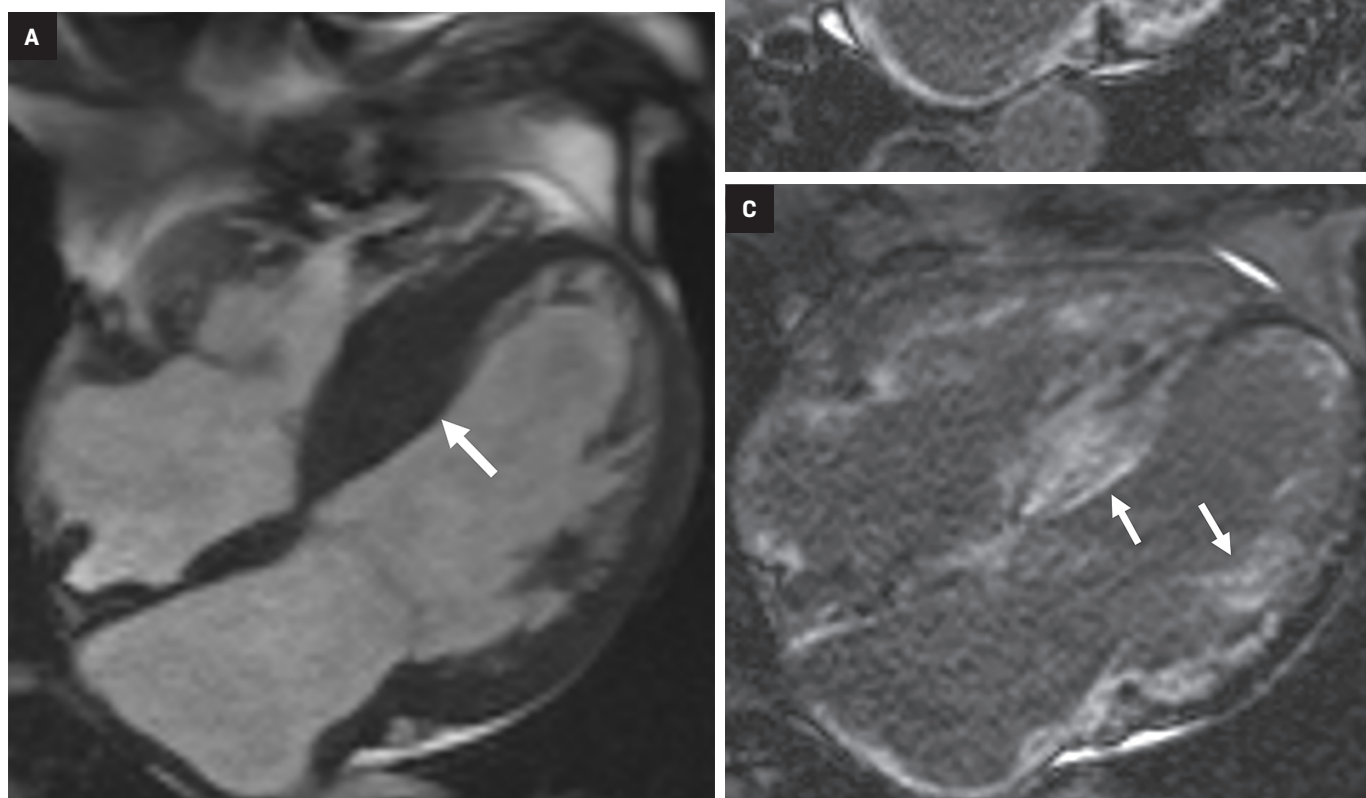

pool nulling, and difficulty nulling the myocardium on T1 scout.⁵ LGE predominates in the basal segments of the myocardium (Figure 1) due to heterogeneous mechanical dysfunction, defined as a myocardial longitudinal strain impairment pattern. Progression from subendocardial (Figure 2) to diffuse transmural LGE (Figure 3) correlates with disease progression.

Atypical patterns of LGE (Figure 4) include focal patchy LGE, sub-epicardial LGE, and diffuse patchy LGE.³ Extensive and transmural LGE

and asymmetric septal thickening are more commonly associated with ATTR amyloidosis.⁶ According to a recent meta-analysis, the sensitivity and specificity of CMR against endomyocardial biopsy reference was found to be 85.7% and 92.0%, respectively.⁷

Recent advancements in cardiac imaging techniques rely on quantitative myocardial assessment to detect cardiomyopathies. Native T1 mapping illustrates the absolute T1 relaxation times on a pixel-by-pixel basis. Unlike LGE, which is influ-

enced by windowing and nulling, T1 mapping enables direct quantification of T1 values. This characteristic allows T1 mapping to potentially identify diffuse structural changes in the myocardium that may not be detectable through other noninvasive methods like LGE.

The primary factors contributing to increased native T1 values are edema (increased tissue water content seen in conditions like acute infarction or inflammation) and an expansion of the interstitial space

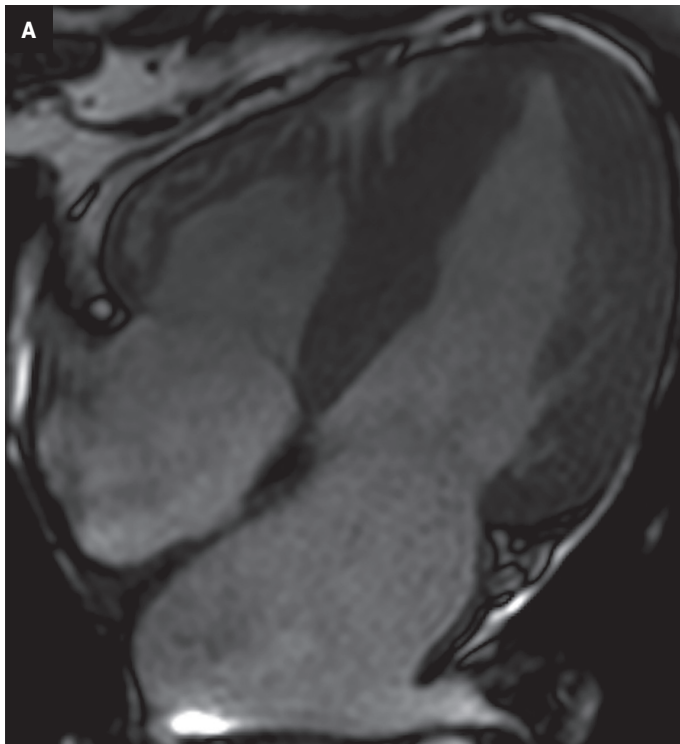

Figure 2. AL amyloidosis. An elderly patient with AS, diastolic dysfunction, LVH, and new multiple myeloma. Four-chamber b-SSFP (A) demonstrates thickened left ventricle with septum measuring 18 mm, maximally. There is multifocal LGE (B) in mid-myocardial and subendocardial distribution. No obstructive features to suggest HCM. Native T1 and ECV were elevated. CMR findings were highly suggestive of amyloidosis. Tc-99 PYP scan was negative. Endomyocardial biopsy confirmed amyloidosis.

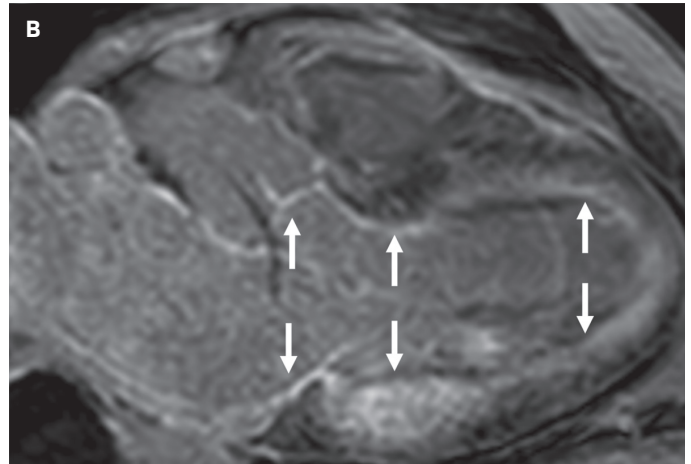

Figure 3. Concomitant AL and ATTR amyloidosis. An elderly patient with CAD, atrial fibrillation and ventricular tachycardia. Four-chamber b-SSFP (A) shows bi-atrial enlargement and severe concentric hypertrophy. There is extensive LGE (B) with LV and RV involvement. Native T1 and ECV were elevated. There was grade 3 uptake on PYP scan (not shown). Endomyocardial biopsy demonstrated AL and wild-type ATTR amyloidosis.



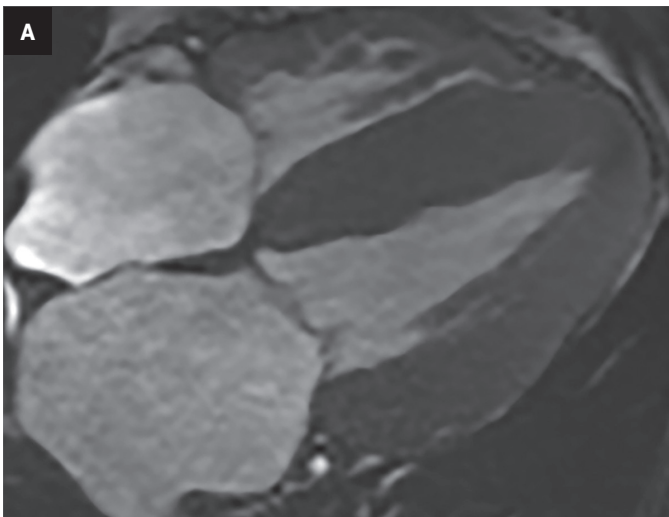

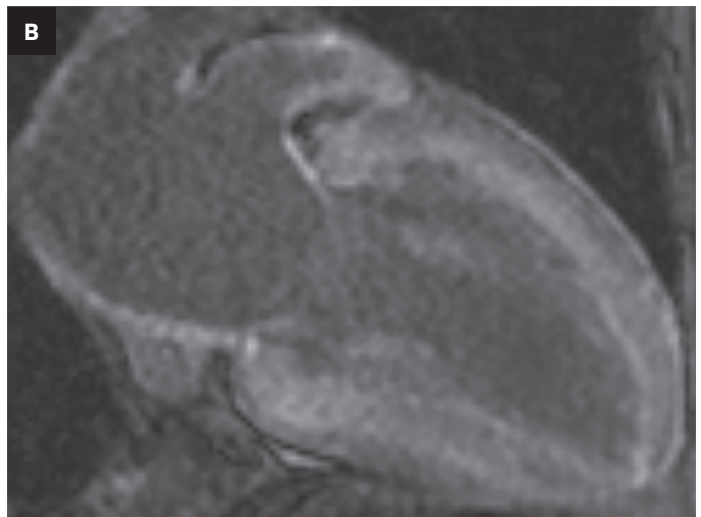

(such as fibrosis in infarction, cardiomyopathy, and amyloid deposition). On the other hand, low native T1 values are associated with lipid overload (eg, Anderson-Fabry disease, lipomatous metaplasia in chronic myocardial infarction) and iron overload. Native T1 values represent a combined signal from myocytes

and ECV, which can sometimes lead to pseudonormalization of abnormal values. Notably, native T1 mapping can be performed even in patients with severe renal impairment, for whom the use of gadolinium-based contrast agents is not suitable.

Contrast-enhanced T1 mapping is primarily used in combination with

native T1 mapping to determine the ECV fraction. Standard gadolinium-based contrast agents are distributed in the extracellular space, leading to a decrease in myocardial T1 relaxation times proportional to the local gadolinium concentration. Consequently, areas with fibrosis and scar tissue exhibit shorter T1 relaxation times,

Figure 4. AL amyloidosis. An adult with HTN, prediabetes, and atrial flutter presented with dyspnea. CMR revealed increased myocardial native T1 and difficulty in nulling the myocardium on T1 scout (not shown). Three-chamber (A) b-SSFP (B) shows concentric thickening of the LV. Patchy, mid-myocardial LGE is present (B). The patient was subsequently found to have subclinical lytic bone lesions and was diagnosed with multiple myeloma. Endomyocardial biopsy confirmed AL-type amyloidosis.



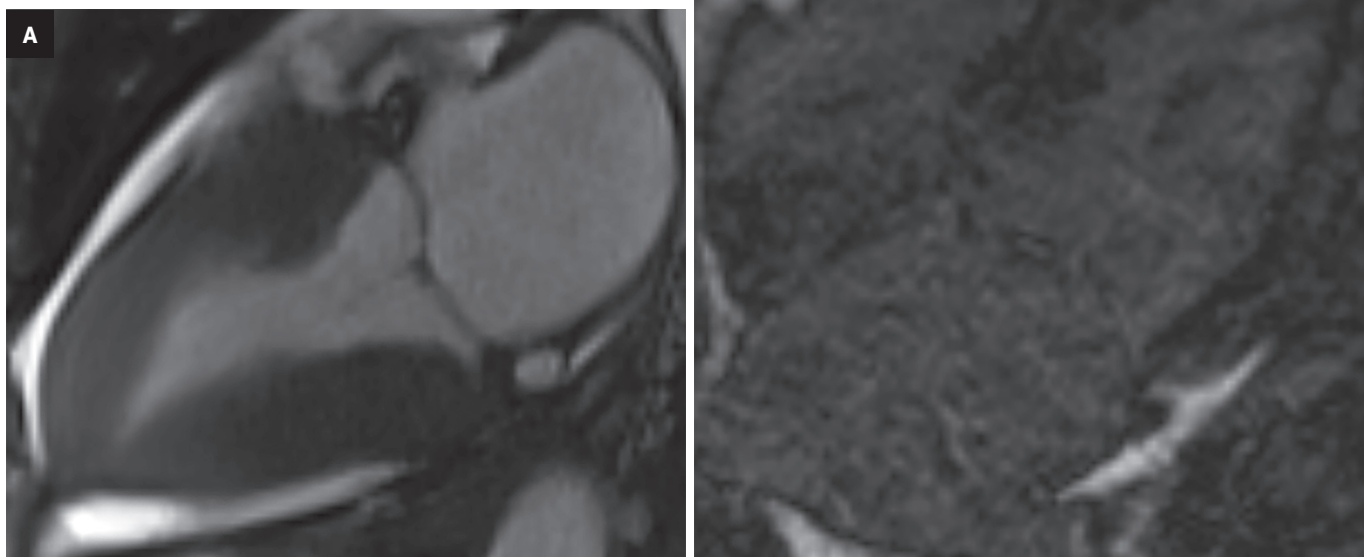

particularly after contrast administration. The hematocrit level reflects the cellular component of blood. Measuring the ECV, which encompasses the interstitium and extracellular matrix, involves obtaining T1 values of myocardial tissue and blood before and after administering contrast agents, along with the patient's hematocrit value. ECV serves as an indicator of myocardial tissue remodeling and provides a measurement unit that aligns with physiological understanding.

Normal ECV values of around 25.3% (at 1.5 T) have been observed in healthy individuals. Apart from amyloid deposition, an increased ECV is commonly associated with excessive collagen deposition, making it a more reliable measure of myocardial fibrosis. Conversely, low ECV values are found in cases of thrombus formation and fat/lipomatous metaplasia. ECV can be calculated for specific myocardial regions or visualized using ECV maps. Elevated native T1 is 89% sensitive and 80% specific, and increased ECV is 93% sensitive and 87% specific for CA.⁸

Mimics and Mimicry

Detecting cardiac amyloidosis on cMRI is challenging despite advancements in imaging techniques. Additionally, the histopathological evidence required to validate CMR interpretations remains limited. Nonischemic and ischemic cardiomyopathies may mimic cardiac amyloid on imaging.

False-Positive Interpretations

The imaging features of CA may overlap with ischemic heart disease, hypertrophic cardiomyopathy (HCM), hypertensive heart disease, acute myocarditis, and other infiltrative disorders like Anderson-Fabry disease and iron overload. In this section, we discuss specific examples of false-positive interpretations and challenges in accurate identification of CA.

Coronary artery disease (CAD) leads to fibrosis of cardiac tissue causing ischemic cardiomyopathy. In ischemic cardiomyopathy, there is subendocardial and transmural

LGE, though the distribution is territorial rather than diffuse. In such instances, quantitative assessment becomes critical. Although native T1 may be increased, ECV is usually normal (Figure 5).

In HCM, asymmetric septal thickening is characteristically seen along with systolic anterior mitral valve movement, causing LV outflow tract (LVOT) obstruction and leading to a high-velocity jet in the LVOT tract. Variations in HCM presentation include apical thickening, symmetric hypertrophy, and absence of LVOT obstruction. The typical LGE pattern seen in HCM is intramyocardial confluent areas representing areas of fibrosis, myocardial disarray, necrosis, and scarring. LGE and T1 mapping play a role in prognostic evaluation.

Poor contrast between blood pool and myocardium, characteristically seen in CA, is nonspecific and can also be seen in HCM. Patients with HCM exhibit high native T1 values as compared to those with healthy hearts or hypertensive heart disease, although the elevation is significantly

Figure 5. CAD. An adult with chronic kidney disease and stroke history presented with acute decompensated heart failure and recurrent large pericardial effusion. Short-axis (A) half-Fourier acquisition, single-shot turbo spin echo (HASTE) shows myocardial thickening and pericardial effusion. There is multifocal mid-myocardial LGE (B, C) and a single apical segment of subendocardial delayed enhancement (C, arrowhead). Poor contrast between the blood pool and the myocardium raised the possibility of amyloidosis. Endomyocardial biopsy was positive for trichrome staining, demonstrating areas of fibrosis. No amyloid was seen on Congo red staining.

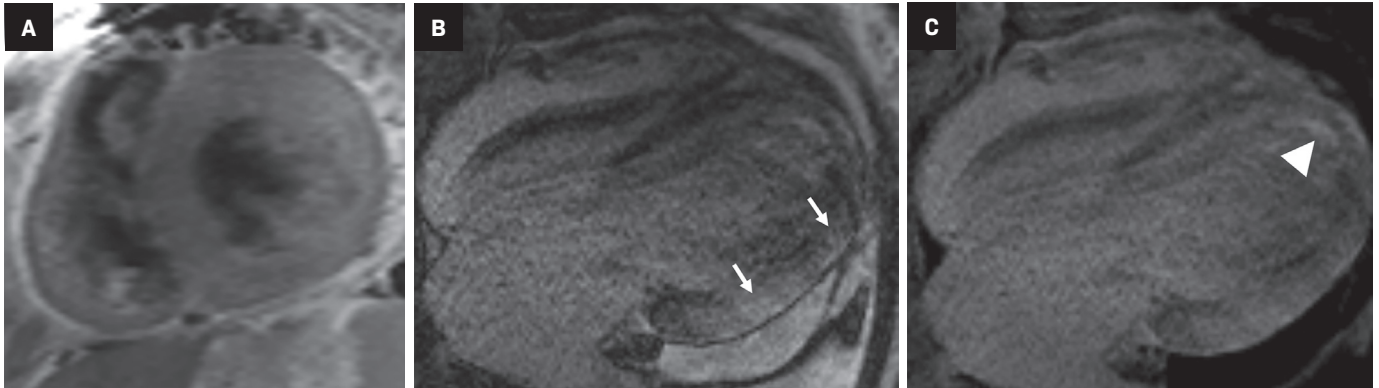

Figure 6. HCM. An elderly patient with HTN, CAD, AS, dyspnea, and AL amyloidosis. LVEF is hyperdynamic and LV is thickened, maximal 21 mm in septum (A, B). Intense mid-myocardial LGE in the basolateral wall (C) and weak confluent LGE across septal, inferior, and lateral walls at the base (D). The absence of LVOT obstruction and LGE basal preponderance pattern favored amyloid. However, the hyperdynamic EF, low LV end systolic volume, normal ECV, and good contrast between blood pool and myocardium favored severe LVH /HCM. Though replacement fibrosis can be seen in HCM, extensive LGE would depress LV EF. Endomyocardial biopsy was negative for amyloid. Scattered foci of cardiomyocyte hypertrophy and significant interstitial fibrosis favored HCM.



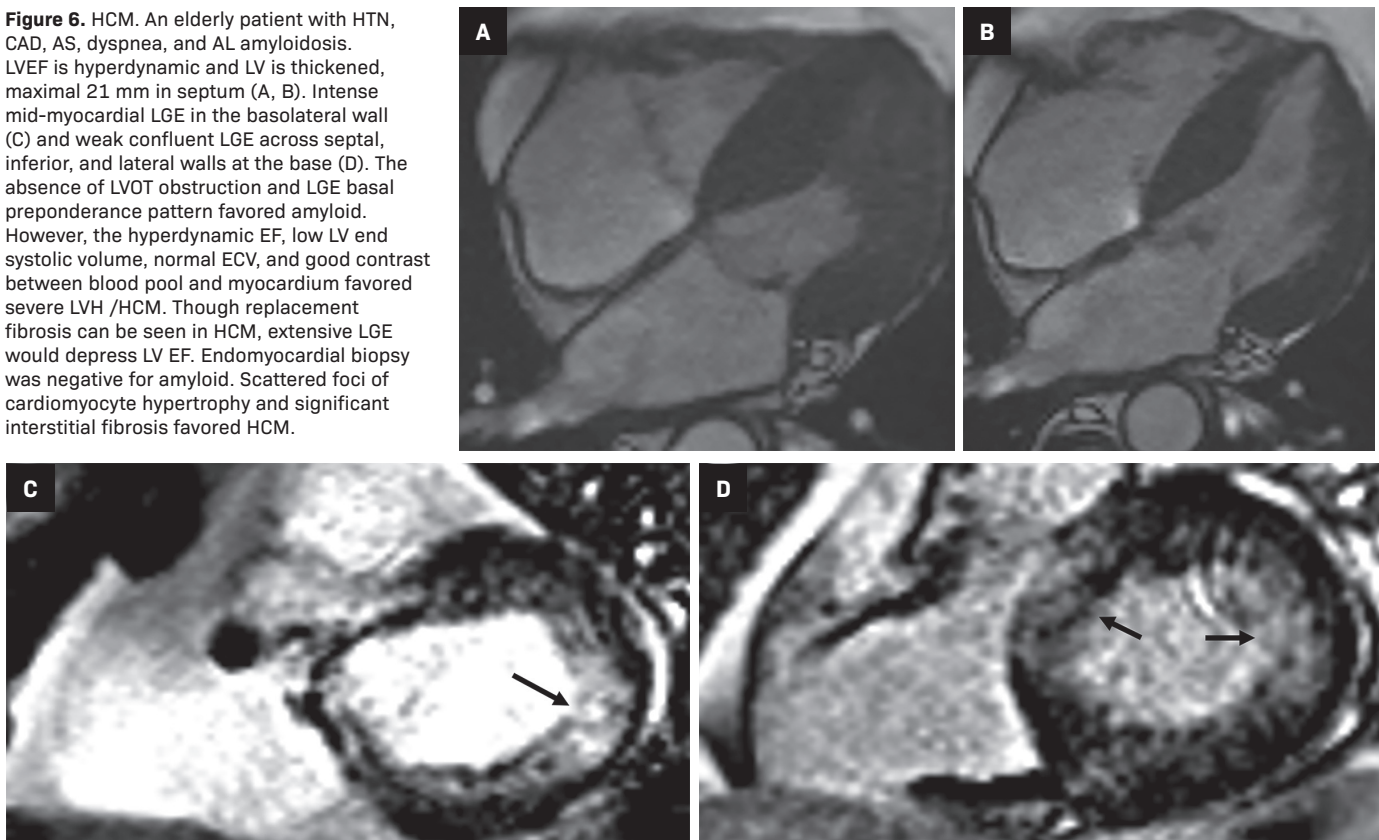

higher in patients with CA.^{9,10,11} In HCM, native T1 and ECV are known to be elevated even in the absence of LGE.¹² If there is diffuse LGE, the ejection fraction will likely be depressed in a patient with HCM (Figure 6).

Hypertensive heart disease can resemble CA because it leads to wall thickening, elevated native T1, and LGE

which can be variable in extent and distribution. Specifically, when there is left-ventricular wall thickening that cannot be accounted for by arterial hypertension (HTN), it is important to consider the possibility of ATTR amyloidosis, especially in older men.¹³ Dilated cardiac chambers and reduced ejection fraction that often accompany

severe hypertensive cardiomyopathy, as well as a normal myocardial nulling pattern, can provide essential clues to distinguish between the two (Figure 7).

Myocarditis can also mimic CA, although it typically presents acutely and in young persons. Endomyocardial biopsy remains the gold standard for the diagnosis of myocarditis, but

Figure 7. Hypertensive cardiomyopathy. An adult with HTN, mild decrease in functional capacity, and dilated cardiomyopathy with reduced LVEF. Four-chamber b-SSFP (A) demonstrates bi-atrial and LV enlargement. There is diffuse, near circumferential myocardial delayed enhancement (B, C, arrows). Native T1 and ECV are mildly elevated, EFs are low, and there is poor contrast between blood-pool and myocardium. Endomyocardial biopsy revealed severe subendocardial fibrosis, amyloid negative.

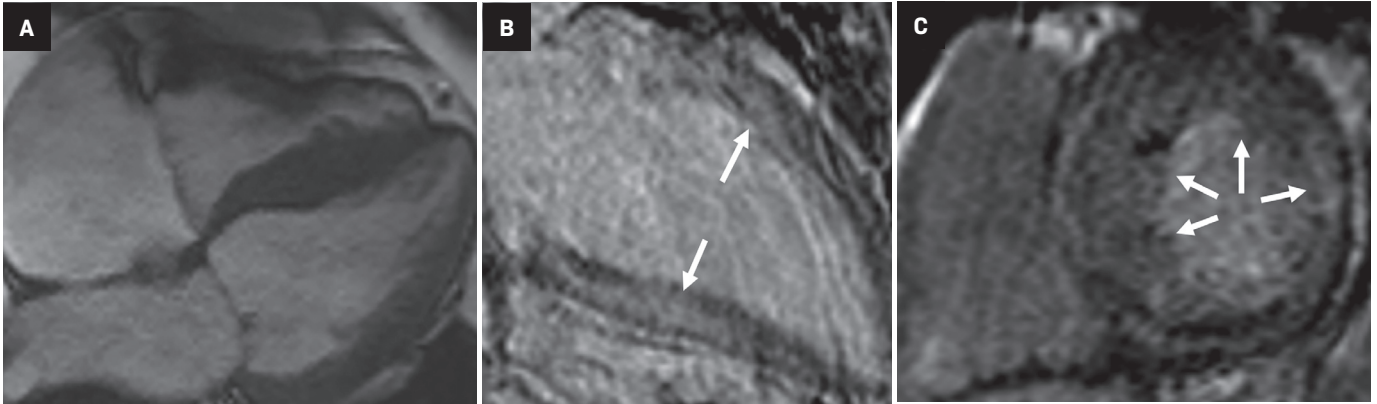

Figure 8. ATTR amyloidosis. An elderly patient with congestive heart failure (CHF) and severe AS. EF was low. Four-chamber b-SSFP (A) shows dilated LV with LVH. PSIR images (B) show patchy areas of mid-myocardial delayed enhancement. The findings were not characteristic of CA. PYP scan was negative for ATTR amyloid (C). Endomyocardial biopsy revealed diffuse fibrosis and Congo red staining. Typing revealed AANF-type and wild type transthyretin amyloidosis.



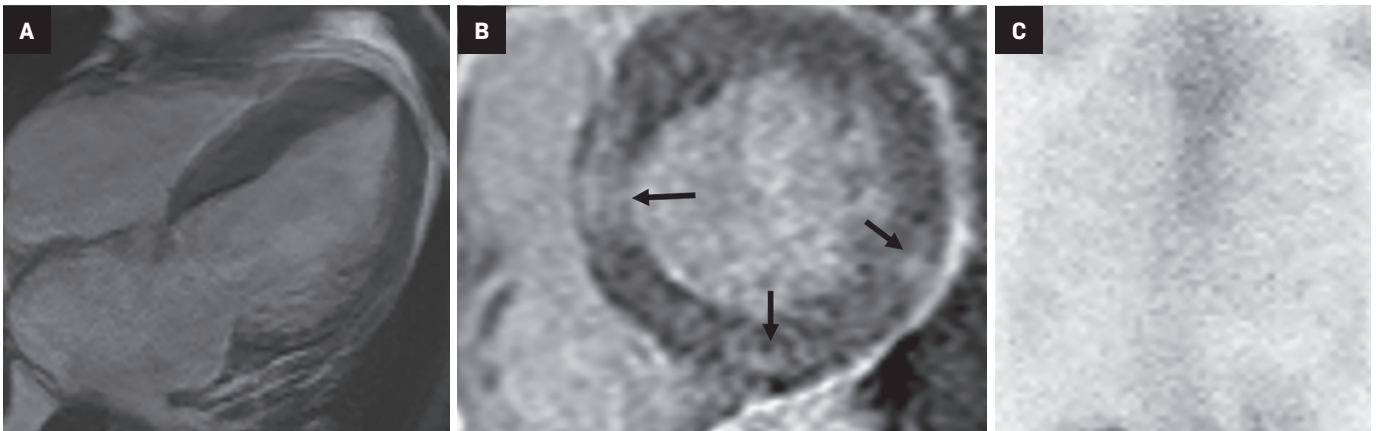

the patchy nature of inflammation causes a low rate of detection of ~35%.¹⁴ CMR typically shows dilated cardiac chambers and a patchy, nonischemic LGE distribution from epicardium to mid-myocardium.¹³

Storage disorders like Anderson-Fabry disease and iron overload can also mimic CA. Fabry disease leads to a typical inferolateral mid-wall LGE pattern. Native T1 values are characteristically decreased and are shown to precede the development of left ventricular hypertrophy (LVH).¹⁵

False-Negative Interpretations

False-negative interpretations can result from the presence of concomitant cardiac pathologies and comor-

bidities, causing atypical imaging findings. The prevalence of calcific aortic stenosis (AS) and CA tends to rise with advancing age, and it is not uncommon for these conditions to coexist in elderly individuals. Identifying CA in patients with AS poses specific challenges owing to similar pathophysiological, clinical, and imaging features between the two conditions. Among individuals with calcifying AS, studies have reported the occurrence of ATTR amyloidosis in approximately 32% of men over age 74.¹⁶ However, more recent research indicates a prevalence ranging from 12 to 16%.^{17,18} Furthermore, patients with both calcifying AS and ATTR amyloidosis have notably poorer survival

rates following valve replacement interventions or surgeries when compared to those without amyloidosis.¹⁹

Therefore, confirming the diagnosis of CA is crucial as it can guide the therapeutic management of AS and potentially involve the utilization of recently developed pharmacological treatments targeting ATTR amyloidosis. Certain features that point toward concomitant CA in patients with AS include a low-voltage ECG despite LVH, severe biventricular hypertrophy, severe LV longitudinal strain with apical sparing, myocardial granular speckling on echocardiography; and extensive LV LGE with elevated ECV on CMR.²⁰ (Figure 8)

Figure 9. ATTR amyloidosis. An elderly patient with primary familial cardiomyopathy, recurrent pulmonary embolism, HTN, and atrial fibrillation, with increased shortness of breath and fatigue. CMR demonstrates moderately dilated left and right atrium, relatively thick proximal interventricular septum. PSIR images show predominantly mesomyocardial, band-shaped, delayed enhancement in the inferolateral wall near the base of the heart (A, B, arrows). Good contrast between the blood pool and myocardium is seen. On inversion time cine scout images (not shown), normal myocardial nulling pattern was seen. Findings were not typical for CA. Endomyocardial biopsy revealed wild-type ATTR amyloidosis.

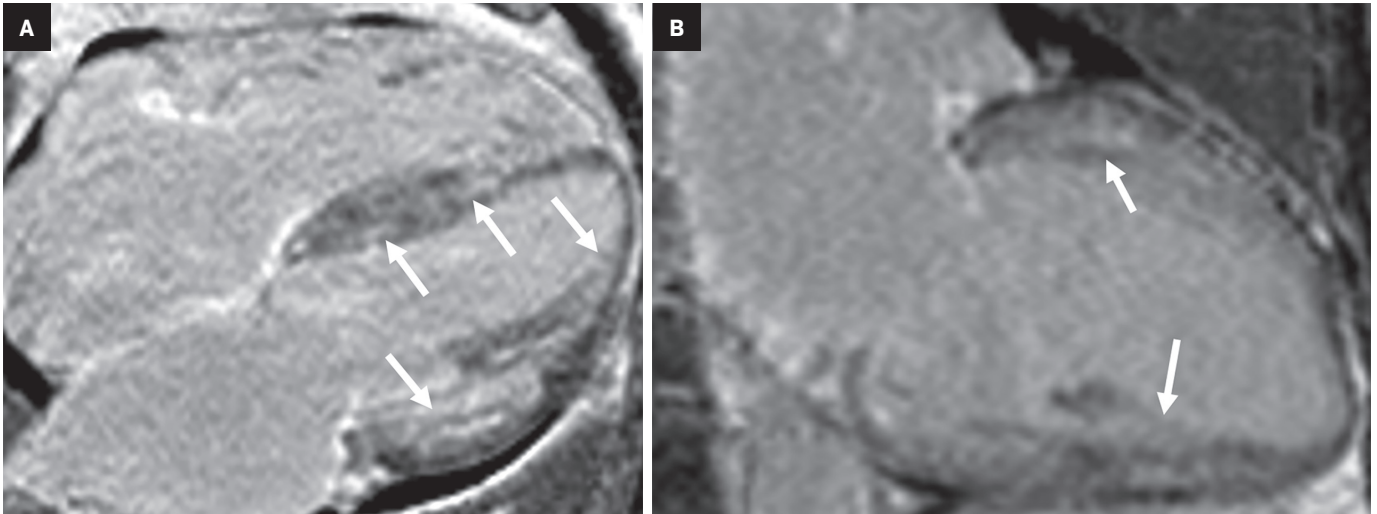

Figure 10. ATTR amyloidosis. An elderly patient with CHF, severe AS, and HTN with suspected sarcoidosis. Four-chamber b-SSFP (A) demonstrates cardiomegaly with dilation of the LA. There is predominant mid-myocardial LGE in the inferoseptum from the base to the mid-LV and the basal lateral/inferolateral wall, and focal LGE at the RV insertion points (B, arrows). Native T1 and ECV were elevated. Findings were thought to be consistent with cardiac sarcoidosis; however, PET was negative. Endomyocardial biopsy revealed ATTR-positive amyloidosis.



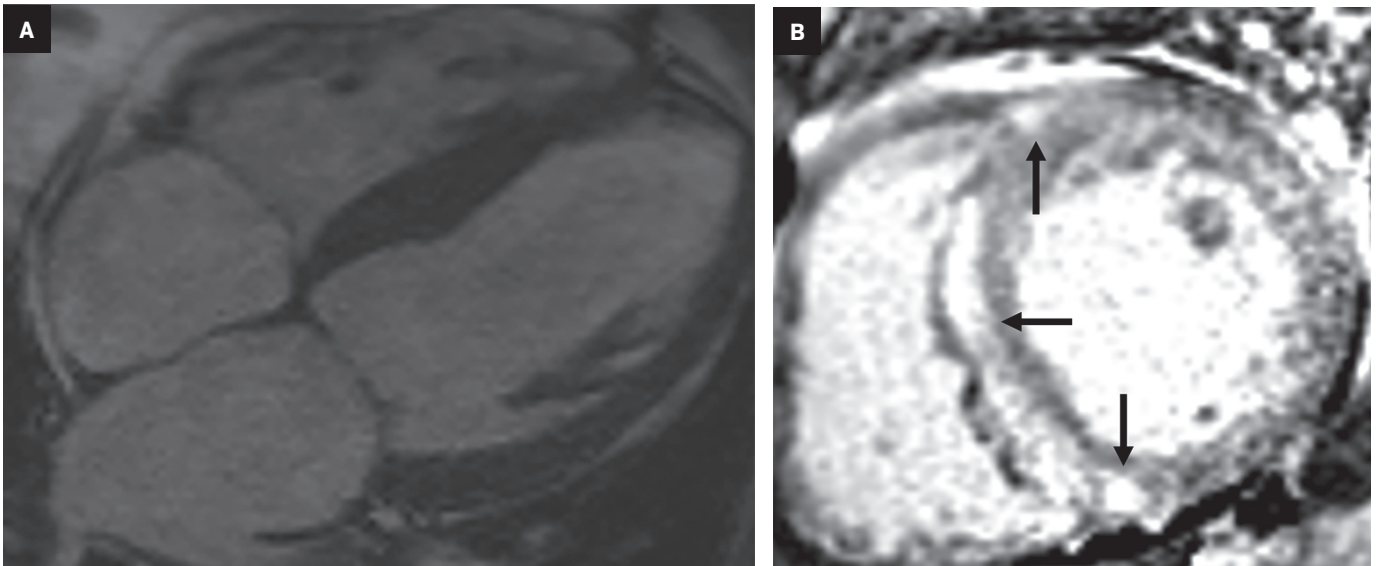

Idiosyncratic myocardial nulling and poor contrast between blood pool and myocardium on inversion recovery sequences are characteristically seen in CA. To an extent, the time chosen to perform LGE sequences is arbitrary, and this can lead to false negative interpretations. Furthermore, poor contrast between the blood pool and myocardium depends on contrast

kinetics, making the procedure nonspecific (Figure 9). Phase-sensitive inversion-recovery (PSIR) sequences reduce the need for optimal null point determination. Cardiac sarcoidosis can resemble CA, as the former has a variety of appearances on CMR and can be transmural and multifocal (Figure 10). Cardiac involvement, associated with a significantly worse prognosis, is found

in about 25% of patients with sarcoidosis at autopsy. Clinically, however, it is only diagnosed in 5% of patients with sarcoidosis.²¹ Like CA, sarcoidosis leads to elevated native T1 and ECV.

Assessment of pretest probability of CA is essential to limit false-negative interpretations. The presence of known TTR gene mutations, together with nonspecific LGE characteristics,

Figure 11. ATTR amyloidosis. An adult who underwent liver transplant with a known *Glu61Gly* (mutated transthyretin) gene variant presented with increased shortness of breath and fatigue. Transthoracic echocardiogram demonstrated LVEF of 45% and mild concentric LVH. Four-chamber b-SSFP (A) demonstrates normal LV size. Delayed enhancement PSIR image (B) shows diffuse, patchy myocardial delayed enhancement from the subendocardium to subepicardium, and mostly involving the lateral wall. Findings are nonspecific and not the typical amyloid pattern. Endomyocardial biopsy showed TTR amyloidosis with *Glu61Gly* gene variant confirming the deposition of transthyretin from the transplanted liver.

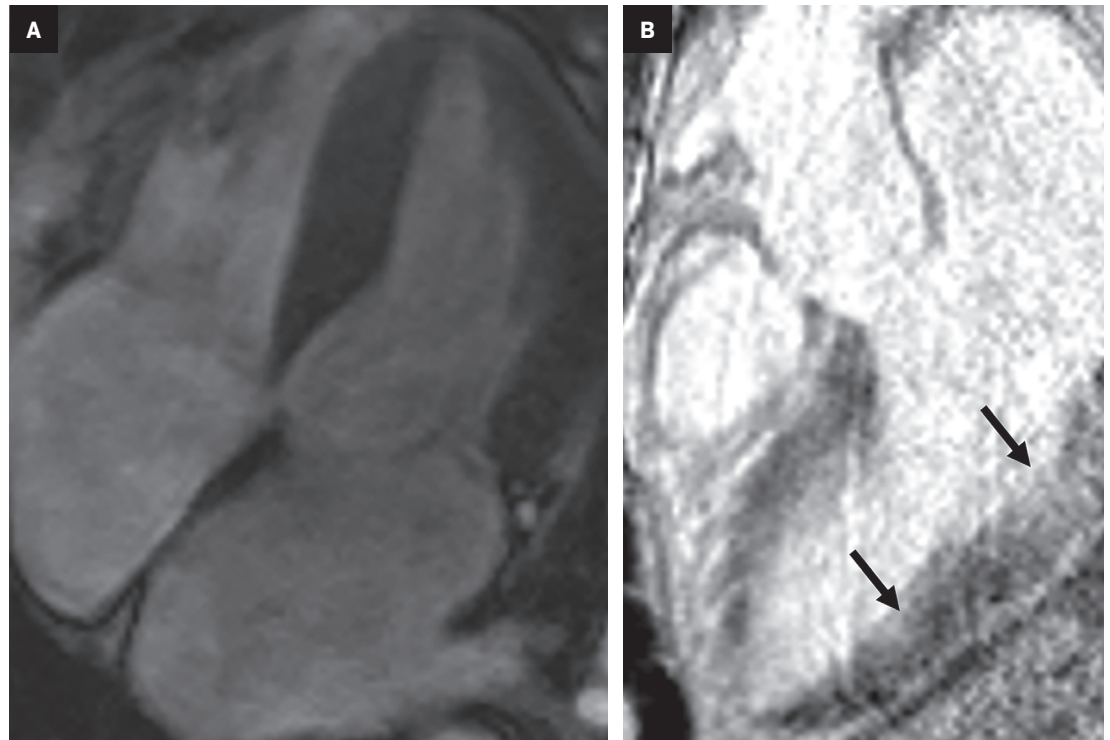

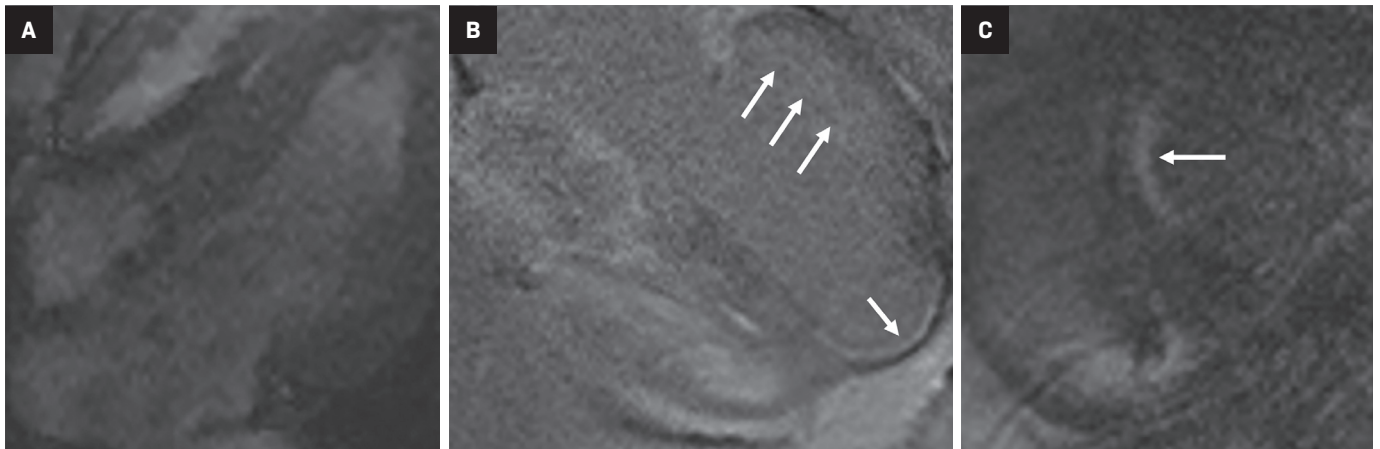

Figure 12. ATTR amyloidosis. An elderly patient with history of atrial fibrillation, ventricular tachycardia, HTN, and CAD presented with heart failure. Four-chamber b-SSFP (A) demonstrates LV thickening. There is LGE in the anterior and anterior septal walls that extends from base to apex; toward the base there is near transmural involvement, while toward the apex, the involvement is more subendocardial than it is transmural, (B, C, arrows). The morphology and distribution of LGE is ischemic. The patient developed chronic heart failure, and PYP scan after a year demonstrated Grade 3 PYP uptake (D), highly suggestive of ATTR amyloidosis. Endocardial biopsy confirmed wild type cardiac ATTR amyloidosis.

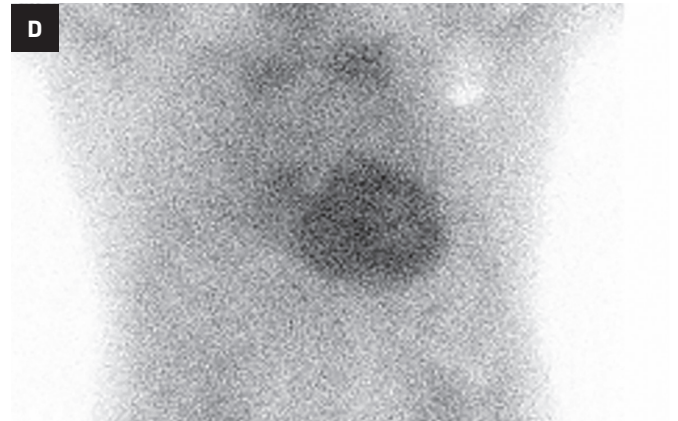

Figure 13. Visual grading system. Planar Tc99 PYP scan demonstrating the uptake of transthyretin amyloid relative to the rib uptake. A = Grade 0, B = Grade 1, C = Grade 2, D = Grade 3.

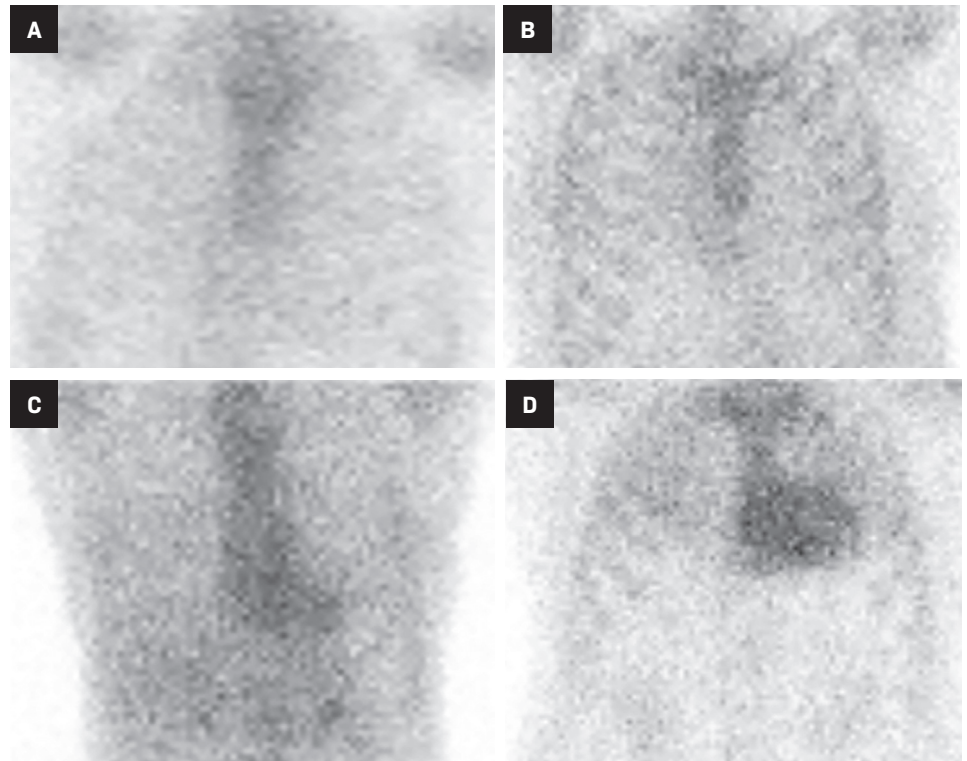

Figure 14. ATTR amyloidosis NM imaging. SPECT/CT Tc-99m PYP scan demonstrating Grade 3 uptake (greater than rib uptake with mild/absent rib uptake). H/CL = 2.62. There is no significant blood pool present.



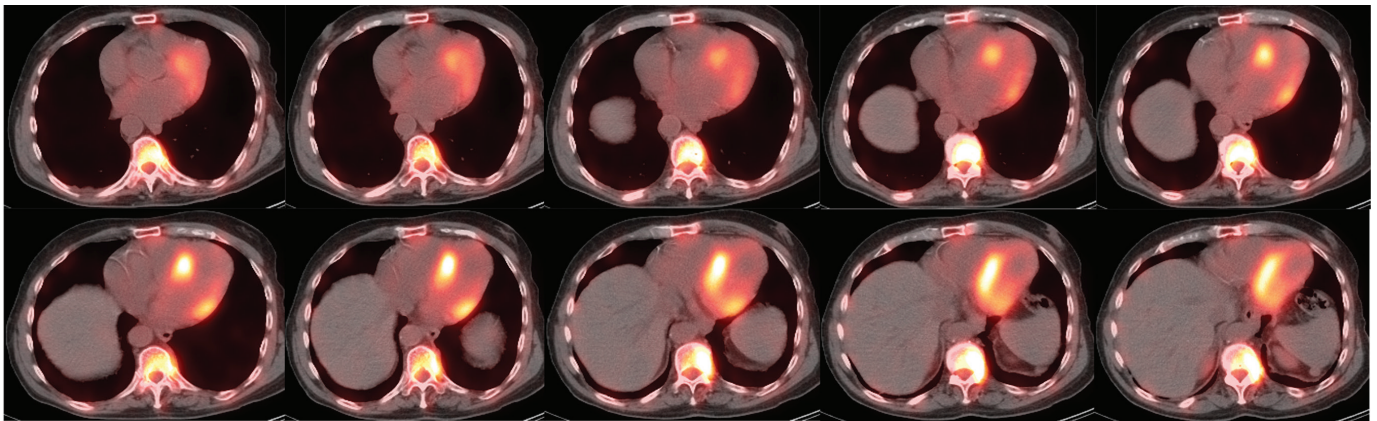

must raise suspicion for ATTR (Figure 11). The TTR gene has over 100 single nucleotide polymorphisms, with 80 confirmed pathogenic mutations. These variations result in variant TTR amyloidosis, which exhibits diverse clinical phenotypes and patterns of inheritance.

Certain mutations, such as V30M and V122I, are associated with cardiac involvement, with V122I being prevalent, and potentially contributing to the development of heart failure, in

the US African American population.²² As more treatments and preventive strategies emerge, the TTR genotype of patients can assist in guiding family screening. A streamlined approach to assessing pretest genetic risk could provide patients and clinicians with valuable guidance when considering genetic testing.

Early CA may cause territorial LGE distribution that mimics ischemic cardiac disease (Figure 12). Quantitative T1 assessment and bone scintigraphy are

useful in such situations to screen patients with nonspecific CMR findings.

Role of Nuclear Imaging

Nuclear imaging plays a significant role in detecting ATTR amyloidosis. The modality offers high specificity (88.6-97.1%) and sensitivity (90.9 - 91.5%)⁴ for distinguishing between ATTR and AL types. In the absence of monoclonal proteins in serum or urine, increased myocardial PYP up-

take has >99% specificity and positive predictive value for cardiac TTR amyloidosis.⁴ Technetium (Tc) -99m PYP, Tc-99m hydroxymethylene diphosphonate (HMDP), and Tc-99m mdicarboxypropane diphosphonate (DPD) bone scans have been used for ATTR CA.²³ Visual grading system (grades 0–3) can be used to quantify Tc-99m uptake for ATTR CA (Figure 13). Uptake of grade 2/3 is considered positive for ATTR cardiac amyloidosis.

False positives may result from blood pool activity in LV and increased adjacent rib uptake. Single photon emission CT (SPECT) enables accurate discrimination of myocardial uptake from cardiac blood pool (Figure 14). Semi-quantitative analysis of myocardial uptake can also be performed using heart-to-whole body (H/WB) ratio or heart-to-contralateral lung (H/CL) ratio. Mean H/WB ratio of ATTR CA is reported to be 10%, while H/CL ratio with a cut-off value of 1.5 can differentiate ATTR from AL. Amyloid-targeting PET tracers ¹¹C-PIB, ¹⁸F-florbetapir, ¹⁸F-florbetaben, and ¹⁸F-flutemetamol are currently being developed.²⁴ Early results with ¹⁸F-florbetapir PET demonstrate higher myocardial uptake for AL than for ATTR.²⁵

Conclusion

No diagnostic test is perfect; false-positives and false-negatives occur throughout diagnostic medicine. Nevertheless, awareness of how similar the conditions we seek to distinguish from CA can look like CA is important. Where the diagnosis can lead to substantial change in management, such as with CA, we advise more liberal pathological correlation.

References

- Gilstrap LG, Dominici F, Wang Y, et al. Epidemiology of cardiac amyloidosis-associated heart failure hospitalizations among fee-for-service medicare beneficiaries in the United States. *Circ Heart Fail*. 2019;12(6):e005407. doi:10.1161/CIRCHEARTFAILURE.118.005407
- Fontana M, Chung R, Hawkins PN, Moon JC. Cardiovascular magnetic resonance for amyloidosis. *Heart Fail Rev*. 2015;20(2):133-144. doi:10.1007/s10741-014-9470-7
- Oda S, Kidoh M, Nagayama Y, et al. Trends in diagnostic imaging of cardiac amyloidosis: emerging knowledge and concepts. *RadioGraphics*. 2020;40(4):961-981. doi:10.1148/rg.2020190069
- Brownrigg J, Lorenzini M, Lumley M, Elliott P. Diagnostic performance of imaging investigations in detecting and differentiating cardiac amyloidosis: a systematic review and meta-analysis. *ESC Heart Fail*. 2019;6(5):1041-1051. doi:10.1002/ehf2.12511
- Maceira AM, Joshi J, Prasad SK, et al. Cardiovascular magnetic resonance in cardiac amyloidosis. *Circulation*. 2005;111(2):186-193. doi:10.1161/01.CIR.0000152819.97857.9D
- Ana M-N, A. TT, Amna A-G, et al. Magnetic resonance in transthyretin cardiac amyloidosis. *J Am Coll Cardiol*. 2017;70(4):466-477. doi:10.1016/j.jacc.2017.05.053
- Kyriakou P, Mouselimis D, Tsarouchas A, et al. Diagnosis of cardiac amyloidosis: a systematic review on the role of imaging and biomarkers. *BMC Cardiovasc Disord*. 2018;18(1):221. doi:10.1186/s12872-018-0952-8
- Pan JA, Kerwin MJ, Salerno M. Native T1 mapping, extracellular volume mapping, and late gadolinium enhancement in cardiac amyloidosis: a meta-analysis. *JACC Cardiovasc Imaging*. 2020;13(6):1299-1310. doi:10.1016/j.jcmg.2020.03.010
- Fontana M, Banyersad SM, Treibel TA, et al. Native T1 mapping in transthyretin amyloidosis. *JACC Cardiovasc Imaging*. 2014;7(2):157-165. doi.org/10.1016/j.jcmg.2013.10.008
- Hinojar R, Varma N, Child N, et al. T1 mapping in discrimination of hypertrophic phenotypes: hypertensive heart disease and hypertrophic cardiomyopathy. *Circ Cardiovasc Imaging*. 2015;8(12):e003285. doi:10.1161/CIRCIMAGING.115.003285
- Karamitsos TD, Piechnik SK, Banyersad SM, et al. Noncontrast T1 mapping for the diagnosis of cardiac amyloidosis. *JACC Cardiovasc Imaging*. 2013;6(4):488-497. doi: 10.1016/j.jcmg.2012.11.013
- Haaf P, Garg P, Messroghli DR, Broadbent DA, Greenwood JP, Plein S. Cardiac T1 mapping and extracellular volume (ECV) in clinical practice: a comprehensive review. *J Cardiovasc Magn Reson*. 2016;18(1):89. doi:10.1186/s12968-016-0308-4
- Rapezzi C, Lorenzini M, Longhi S, et al. Cardiac amyloidosis: the great pretender. *Heart Fail Rev*. 2015;20(2):117-124. doi:10.1007/s10741-015-9480-0
- Georgiopoulos G, Figliozzi S, Sanguineti F, et al. Prognostic impact of late gadolinium enhancement by cardiovascular magnetic resonance in myocarditis. *Circ Cardiovasc Imaging*. 2021;14(1):e011492. doi:10.1161/CIRCIMAGING.120.011492
- Pica S, Sado DM, Maestrini V, et al. Reproducibility of native myocardial T1 mapping in the assessment of Fabry disease and its role in early detection of cardiac involvement by cardiovascular magnetic resonance. *J Cardiovasc Magn Reson*. 2014;16(1):99. doi:10.1186/s12968-014-0099-4
- Cavalcante JL, Rijal S, Abdelkarim I, et al. Cardiac amyloidosis is prevalent in older patients with aortic stenosis and carries worse prognosis. *J Cardiovasc Magn Reson*. 2017;19(1):98. doi:10.1186/s12968-017-0415-x
- Christian N, R. SP, P. PK, et al. Prevalence and outcomes of concomitant aortic stenosis and cardiac amyloidosis. *J Am Coll Cardiol*. 2021;77(2):128-139. doi:10.1016/j.jacc.2020.11.006
- Castaña A, Narotsky DL, Hamid N, et al. Unveiling transthyretin cardiac amyloidosis and its predictors among elderly patients with severe aortic stenosis undergoing transcatheter aortic valve replacement. *Eur Heart J*. 2017;38(38):2879-2887. doi:10.1093/eurheartj/ehx350
- Treibel TA, Fontana M, Gilbertson JA, et al. Occult transthyretin cardiac amyloid in severe calcific aortic stenosis. *Circ Cardiovasc Imaging*. 2016;9(8):e005066. doi:10.1161/CIRCIMAGING.116.005066
- Ternacle J, Krapf L, Mohty D, et al. Aortic stenosis and cardiac amyloidosis: JACC review topic of the week. *J Am Coll Cardiol*. 2019;74(21):2638-265. doi: 10.1016/j.jacc.2019.09.056
- Hotta M, Minamimoto R, Awaya T, Hiroe M, Okazaki O, Hiroi Y. Radionuclide imaging of cardiac amyloidosis and sarcoidosis: roles and characteristics of various tracers. *RadioGraphics*. 2020;40(7):2029-204. doi:10.1148/rg.2020200068
- Ruberg FL, Berk JL. Transthyretin (TTR) cardiac amyloidosis. *Circulation*. 2012;126(10):1286-1300. doi:10.1161/CIRCULATIONAHA.111.078915
- Perugini E, Guidalotti PL, Salvi F, et al. Noninvasive etiologic diagnosis of cardiac amyloidosis using ^{99m}Tc-3,3-diphosphono-1,2-propanodicarboxylic acid scintigraphy. *J Am Coll Cardiol*. 2005;46(6):1076-1084. doi:10.1016/j.jacc.2005.05.073
- Gallegos C, Miller EJ. Advances in PET-based cardiac amyloid radiotracers. *Curr Cardiol Rep*. 2020;22(6):40. doi:10.1007/s11886-020-01284-3
- Dorbala S, Vangala D, Semer J, et al. Imaging cardiac amyloidosis: a pilot study using ¹⁸F-florbetapir positron emission tomography. *Eur J Nucl Med Mol Imaging*. 2014;41(9):1652-1662. doi:10.1007/s00259-014-2787-6